



## **Telescopic Removal of a Subglottic Foreign Body in a Child: A Case Report**

**U. A. Oparaodu <sup>a</sup> and S. N. Uyanwanne <sup>b\*</sup>**

<sup>a</sup> *Department of Surgery, College of Medical Sciences, Rivers State University, Port Harcourt, Rivers State, Nigeria.*

<sup>b</sup> *Department of Ear, Nose and Throat Surgery, University of Port-Harcourt Teaching Hospital, Port Harcourt, Rivers State, Nigeria.*

### **Authors' contributions**

*This work was carried out in collaboration between both authors. Both authors read and approved the final manuscript.*

### **Article Information**

#### Editor(s):

- (1) Dr. Vasil Simeonov, Sofia University St. Kliment Ohridski, Bulgaria.
- (2) Dr. Hab. Mariusz Cycon, Medical University of Silesia, Poland.

#### Reviewers:

- (1) Florin Filip, University of Suceava, Romania.
- (2) Farid Hajibonabi, Emory University, United States.
- (3) Duong Dieu, Nguyen Tat Thanh University, Vietnam.

Complete Peer review History, details of the editor(s), Reviewers and additional Reviewers are available here: <https://www.sdiarticle5.com/review-history/83828>

**Received 23 October 2021**

**Accepted 25 December 2021**

**Published 30 December 2021**

**Case Study**

### **ABSTRACT**

The foreign body ranges from metallic to non-metallic household materials of different shapes and sizes. Foreign body aspiration in the airway is not an uncommon problem and is one of the causes of morbidity and mortality affecting children which requires prompt diagnosis and management. A child presenting in severe respiratory distress with upper airway obstruction may require urgent relief of the upper airway obstruction. A 6 years old male child presented to the Children Emergency Ward (CHEW) on account of aspiration of trunking nail of one hour duration prior to presentation while playing with it in his mouth. There was associated noisy breathing, respiratory distress and cough. At presentation, he was restless and stridulous. The respiratory rate was 60 cycles per minute, Peripheral oxygen saturation (SPO<sub>2</sub>) was 85%, reduced air entry in both lung fields and no crepitation on chest examination. A diagnosis of foreign body (trunking nail) in the larynx was made. Patient was worked up for emergency tracheostomy. Intraoperative finding showed a metallic trunking nail, with plastic component. The foreign body was grasped with the attached forceps of the telescope with the tip facing upwards and carefully extracted without injury to the surrounding structures. No intraoperative complication was noted, patient was admitted into the ward, given medications and observed for a few days. He was later weaned off the tracheostomy tube and discharged home in a stable clinical condition.

*Keywords: Foreign body; bronchoscopy; telescope; trunking nail; tracheostomy.*

## 1. INTRODUCTION

Foreign body aspiration in children is a common occurrence globally. It is a well-known life – threatening emergency seen among pediatric age group in our environment. The most affected age group is 3-5 years [1]. The prevalence of foreign body in the airway in young children could be due to their lack of molar teeth, poor swallowing of food, with a tendency to put objects in the mouth and weak protective laryngeal reflexes at that age [1,2].

The foreign body ranges from metallic to non-metallic household materials of different shapes and sizes [3]. It could also be organic or inorganic materials. The organic substances may be groundnuts, maize seeds, water melon seeds, beans etc, while inorganic materials include needles, nails, whistles, toy parts or beads [1]. The foreign body can lodge in any of the regions of the larynx or tracheobronchial tree.

Clinical prognosis of foreign body aspiration varies depending on the type, size, localization of the aspirated material, the degree of airway obstruction, the child's age and time of presentation to the healthcare facility [2,4]. A child presenting in severe respiratory distress with upper airway obstruction may require urgent relief of the upper airway obstruction or tracheobronchial tree toileting through tracheostomy before definitive laryngoscopy or bronchoscopy and foreign body removal. The advent of telescopic bronchoscopy has improved the outcome of due to better visualization with the aid of the telescope [4,5].

We present a case of trunking cable nail in the subglottic region of a child seen in the University of Port-Harcourt Teaching Hospital, Port-Harcourt, Nigeria who had telescopic bronchoscopy and foreign body removal.

## 2. CASE PRESENTATION

A 6 years male child presented to the Children Emergency Ward (CHEW) on account of aspiration of trunking nail of an hour duration prior to presentation while playing with it in his mouth. There was associated noisy breathing, respiratory distress and cough. At presentation, he was restless and stridulous. The respiratory rate was 60 cycles per minute, Peripheral oxygen saturation (SPO<sub>2</sub>) was 85% reduced air entry in both lung fields and no crepitation on chest examination. Plain radiograph of the soft tissue neck done showed nail in the larynx with the tip facing upward as shown in Plate 3 and 4. A diagnosis of foreign body (trunking nail) in the larynx was made. Patient was worked up for emergency tracheostomy, telescopic bronchoscopy and foreign removal with a grasping forceps. Intraoperative finding showed a metallic trunking nail, with plastic component still attached as shown in Plate 4. This foreign body was trapped in the subglottic region with the tip of the nail facing upward. The foreign body was grasped with the attached forceps of the telescope with the tip facing upwards and carefully extracted without injury to the surrounding structures. No intraoperative complication was noted, patient was admitted into the ward, given medications and observed for a few days. He was later weaned off the tracheostomy tube and discharged home in a stable clinical condition.



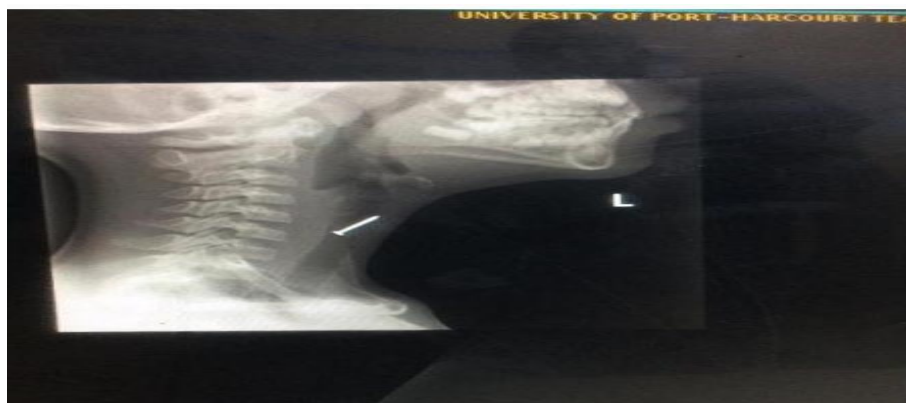

**Plate 1. Showing lateral soft tissue neck xray with a radiopaque foreign body in the larynx**



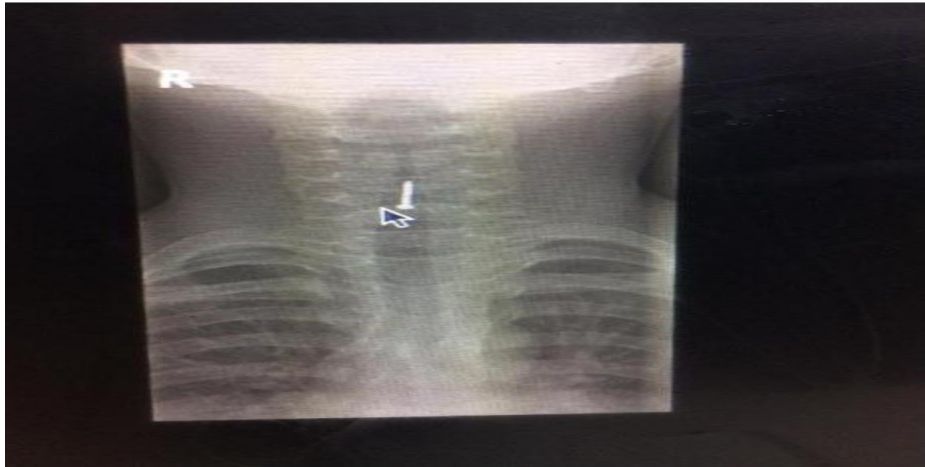

**Plate 2. X-ray soft tissue neck anterior posterior view showing a foreign body**



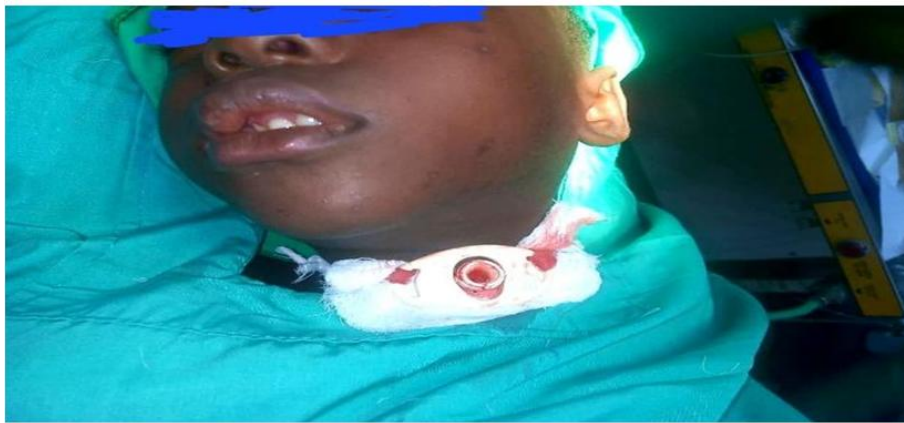

**Plate 3. Showing tracheostomy done prior to extraction**



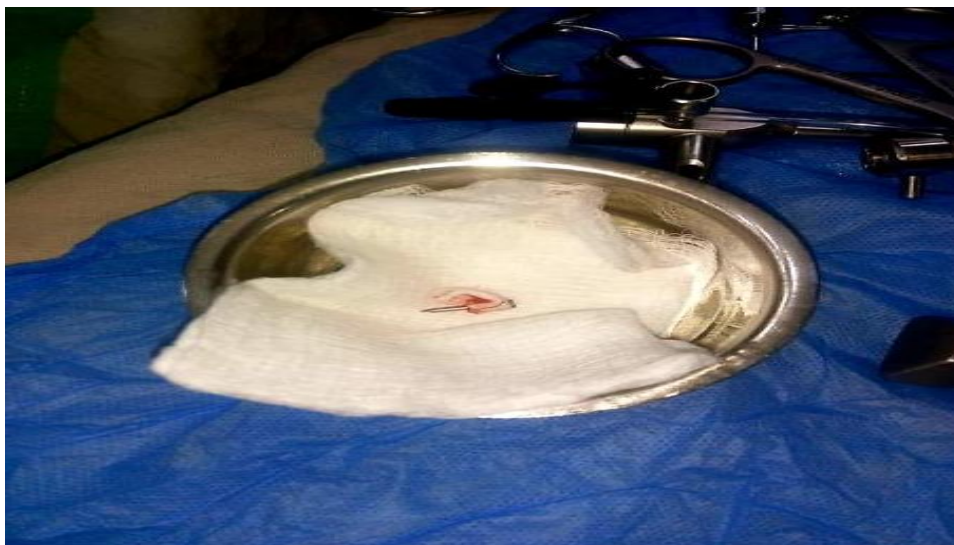

**Plate 4. Showing the foreign body (trunking nail after extraction)**

### 3. DISCUSSION

Foreign body aspiration in the airway is not an uncommon problem and is one of the causes of morbidity and mortality affecting children which requires prompt diagnosis and management [6-8]. The severity depends on the type of foreign body and its location. Organic foreign bodies such as nuts cause chemical reactions and irritation of the airway mucosa resulting in inflammation [7]. This in turn results in respiratory distress when located anywhere in the tracheobronchial tree especially an upper airway obstruction if located in the upper airway.

This case involves a trunking nail foreign body which comprises of a nail and a plastic component. The location of the foreign body can present with symptoms of stridor which can be inspiratory, expiratory or mixed depending on the location of the foreign body, other symptoms such as, respiratory distress or upper airway obstruction may occur in patients with foreign body aspiration. However, there are few cases where the patient may be asymptomatic, sometimes the diagnosis may be due to an incidental finding [8]. In this case, a radiologic investigation was done urgently to confirm the location of this foreign body which was a guide in management.

Foreign bodies may be radio opaque or radiolucent [9]. There however are instances where radiologic findings may not capture the foreign body and diagnostic bronchoscopy with or without foreign body removal is done based on history and clinical assessment [10]. This trunking nail had a radiopaque component that was easily visualized on Xrays as seen in Plates 1 and 2. This gave a guide on management options to reduce morbidity and mortality for this child.

An emergency tracheostomy was done in this case to relieve the upper air way obstruction and aid as a route for anesthesia prior to retrieval of the foreign body. The cuffed endotracheal tube used protected the airway from any bleeding that may occur due to the retrieval and also to prevent migration of the foreign body if displaced during retrieval as noted in other studies [11].

The process of removal of foreign body in the larynx and bronchus can result in inflammation of the larynx causing upper airway obstruction post operatively, this can be addressed by either a tracheostomy tube in place or minimal attempts

with adequate post operative care to reduce inflammation of the airway. In the index case, a tracheostomy tube was already in place prior to the extraction and maintained post operatively for a few days before commencement of the weaning process.

The use of a telescope with an attached grasping forceps made the extraction of the foreign body easier compared to the use of a rigid bronchoscope [12-14]. The telescope provides a better illumination, magnification which aids in better visibility to grasp the foreign body and remove it with minimal injury to surrounding structures [15]. Minimal attempts at removal reduces the morbidity of the patient and thus fast recover and a shorter hospital stay [16-18].

### 4. CONCLUSION

Foreign body aspiration in a child is not an uncommon finding which can result in further morbidity and mortality. A high index of suspicion, urgent review and investigations can help to confirm the diagnosis.

The use of a telescope which provides a good illumination and magnification encourages a precise extraction of the foreign body with minimal injury to surrounding structures. This study therefore highlights the importance of the appropriate instruments and expertise in foreign body removal resulting in a better outcome with less complication.

### ETHICAL APPROVAL

As per international standard or university standard written ethical approval has been collected and preserved by the author(s).

### CONSENT

As per international standard or university standard, patients' written consent has been collected and preserved by the author(s).

### COMPETING INTERESTS

Authors have declared that no competing interests exist.

### REFERENCES

1. Abdulazeez OA, Illiyasu YS. Inhaled foreign bodies in a paediatric population at AKTH, Kano-Nigeria. Niger Med J 2014;55(1), 77.

2. Onotai LO, Ebong ME. The pattern of foreign body impactions in the tracheobronchial tree in UPTH, Port-Harcourt. *Med J.* 2011;5:130-5.
3. Nwogbo AC, Eke N. Oesophageal foreign body in Port-Harcourt. *Med J.* 2012; 6(2):211-214.
4. Nagehan A, Dincer Y, Selcuk K. Evaluation of foreign body aspiration cases in our pediatric intensive care unit: Single-centre experience. *Turk Pediatri.* 2019;54(1):44-48.
5. Falase B, Sanusi M, Majekodunmi A, Ifeoluwa A, Oke D. Preliminary experience in the management of tracheobronchial foreign bodies in Lagos. *Pan Afr Med J* 2013;15:31.
6. Osuji AE, Nwogbo A. The role of bronchoscopy in foreign body aspiration in children. *Otolaryngol* 2019;9:372.
7. Natesh V, Bhandary S, Chettri ST, Prasad B, Koirala S, Natesh DR, Dharan N. Review of current management of rigid bronchoscopy in children: experience with telescopic removal of pulmonary foreign bodies. *World articles Ear Nose Throat.* 2012;5:1.
8. Singh H, Parakh A. Tracheobronchial foreign body aspiration in children. *Clinical pediatrics.* 2014;53(5):415-9.
9. Naragund AI, Mudhol RS, Harugop AS, Patil PH, Hajare PS, Metgudmath VV. Tracheo-bronchial foreign body aspiration in children: a one year descriptive study. *Indian Journal of Otolaryngology and Head & Neck Surgery.* 2014;66(1):180-5.
10. Hoeve LJ, Rombout J, Pot DJ. Foreign body aspiration in children. The diagnostic value of signs, symptoms and pre-operative examination. *Clinical Otolaryngology & Allied Sciences.* 1993; 18(1):55-7.
11. Onotai L and Ureh O. A Survey of Laryngological Surgeries As Seen in Two Centres in A Resource Poor Country. *Glob J Oto.* 2017;4(1):555621. DOI: 10.19080/GJO.2017.04.555628
12. Pawar DK. Dislodgement of bronchial foreign body during retrieval in children. *Pediatric Anesthesia.* 2000;10(3):333-5.
13. Dikensoy O, Usalan C, Filiz A. Foreign body aspiration: clinical utility of flexible bronchoscopy. *Postgraduate medical journal.* 2002;78(921):399-403.
14. Ramírez-Figueroa JL, Gochicoa-Rangel LG, Ramírez-San Juan DH, Vargas MH. Foreign body removal by flexible fiberoptic bronchoscopy in infants and children. *Pediatric pulmonology.* 2005;40(5):392-7.
15. Tang LF, Xu YC, Wang YS, Wang CF, Zhu GH, Bao XE, Lu MP, Chen LX, Chen ZM. Airway foreign body removal by flexible bronchoscopy: experience with 1027 children during 2000–2008. *World Journal of Pediatrics.* 2009;5(3):191-5.
16. Onotai L O, Ureh O. Upper Airway Obstruction in a Resource Poor Country: An Etiological Profile and Management Outcome. *Glob J Oto* 2017;6(1):555678. DOI: 10.19080/GJO.2017.06.555678
17. Lee FP. Removal of fish bones in the oropharynx and hypopharynx under video laryngeal telescopic guidance. *Otolaryngology—Head and Neck Surgery.* 2004;131(1):50-3.
18. Mathur NN, Pradhan T. Rigid pediatric bronchoscopy for bronchial foreign bodies with and without Hopkins telescope. *Indian pediatrics.* 2003;40(8):761-5

© 2021 Oparaodu and Uyanwanne; This is an Open Access article distributed under the terms of the Creative Commons Attribution License (<http://creativecommons.org/licenses/by/4.0>), which permits unrestricted use, distribution, and reproduction in any medium, provided the original work is properly cited.

*Peer-review history:*

*The peer review history for this paper can be accessed here:*  
<https://www.sdiarticle5.com/review-history/83828>