

# International Journal of TROPICAL DISEASE & Health

31(4): 1-11, 2018; Article no.IJTDH.42095 ISSN: 2278–1005, NLM ID: 101632866

## Rheumatoid Arthritis in Image of Magnetic Resonance: A Proposal for Review of Literature

Rebeson Moraes da Silva<sup>1\*</sup>, Daniele Salgado de Sousa<sup>2,3</sup>, Fábio Salgado da Silva<sup>4</sup>, Ysadora Maria Rodrigues Pinto<sup>5</sup>, Dhiego Lima Costa<sup>6,7</sup>, Matheus Pinheiro<sup>8</sup> and Vitor Hugo Auzier Lima<sup>2,9</sup>

<sup>1</sup>CIMAS Institute of Education, São Paulo, Brazil.
<sup>2</sup>Department of Biotechnology, UFPA - Federal University of Pará, Pará, Brazil.
<sup>3</sup>Department of Natural Sciences, UFPA - Federal University of Pará, Pará, Brazil.
<sup>4</sup>Department of Medicine, UEPA - University of the State of Pará, Brazil.
<sup>5</sup>Department of Social Assistance, FAMAZ - Metropolitan Faculty of Amazon, Pará, Brazil.
<sup>6</sup>Department of Biology, UFPA - Federal University of Pará, Pará, Brazil.
<sup>7</sup>Department of Environmental Microbiology, UFPA - Federal University of Pará, Brazil.
<sup>8</sup>Department of Exercise Physiology, CESUPA - Pará State University Center, Brazil.
<sup>9</sup>Department of Physiotherapy, UEPA - State University of Pará, Pará, Brazil.

#### Authors' contributions

This work was carried out in collaboration with all authors. The author RMS designed the study, wrote the protocol, managed the bibliographic research and wrote the first draft of the manuscript. The authors DSS and VHAL were the majority of supervisors who reviewed the manuscript and made the necessary corrections. Author FSS was the third reviewer, managed the feasibility analyzes of the study and translator. Author YMRP was assistant in bibliographical research. Authors DLC and MP were the scientific advisors, and payers of this article. All authors read and approved the final manuscript.

#### Article Information

DOI: 10.9734/IJTDH/2018/42095 <u>Editor(s)</u>: (1) Payala vijayalakshmi, Department of Microbiology, Gitam Institute of Medical Sciences and Research, Gitam University, India. (2) Shankar Srinivasan, Department of Health Informatics, University of Medicine & Dentistry of New Jersey, USA. (3) Nicolas Padilla-Raygoza, Professor, Department of Nursing and Obstetrics, Division of Health Sciences and Engineering, Campus Celaya Salvatierra, University of Guanajuato, Mexico. <u>Reviewers:</u> (1) Tamer A. Gheita, Cairo Unviersity, Egypt. (2) Carlos Alberto Cañas Dávila, Universidad Icesi Cali, Colombia. (3) Parth Trivedi, C. M. Patel College of Physiotherapy, India. Complete Peer review History: <u>http://www.sciencedomain.org/review-history/25745</u>

> Received 4<sup>th</sup> May 2018 Accepted 12<sup>th</sup> July 2018 Published 31<sup>st</sup> July 2018

**Review Article** 

\*Corresponding author: Email: reb.moraes@hotmail.com;

## ABSTRACT

Rheumatoid arthritis is a chronic polyarthritis of unknown etiology resulting in progressive destruction of bone and joint failure may be assessed by methods OMERACT group as RAMRIS, resulting tool advances in MRI. Objective: This study aimed to offer a new reading of magnetic resonance imaging in the diagnosis and monitoring of rheumatoid arthritis, describing results obtained by various authors using the criteria of OMERACT (Measurements of Results in Clinical Trials of Rheumatoid Arthritis) / RAMRIS (Rheumatoid Arthritis Counting System in Magnetic Resonance Imaging), suggesting it as a method of diagnosis and monitoring of disease. Materials and Methods: We used recent articles, publications in editorials and master's theses on the criterion of literature to which the present review is based. Articles from more distant dates for 5 years were also used by having indispensability for this study. Results: MRI proved to be the best method of diagnosis and monitoring of rheumatoid arthritis and applied the criteria of OMERACT group through RAMRIS. The RAMRIS is shown to be able to guide the best diagnostic evaluations and proof of therapeutic efficiency in the use of disease-modifying medicines. Conclusion: The method RAMRIS protocols can be played on most services, requiring radiologists trained on the criteria of OMERACT group to be introduced to their routines.

Keywords: RAMRIS; rheumatoid arthritis; magnetic resonance.

### **1. INTRODUCTION**

The constant advances of MRI (magnetic resonance imaging) provided new methods for early diagnosis and monitoring of RA (rheumatoid arthritis), as well as the possibility of proving the efficacy of disease-modifying drugs [1].

RA is a chronic polyarthritis of unknown etiology that results in progressive destruction of bone tissue and joint disability and can be assessed by OMERACT group methods [1].

Results in Clinical Trials of Rheumatoid Arthritis), such as RAMRIS (Rheumatoid Arthritis Counting System in Magnetic Resonance Imaging). This method showed efficacy in longitudinal studies and was suggested as a means of positioning the disease in studies reported in the literature [1,2,3].

RAMRIS is a method of the OMERACT group that scores the damage caused by RA, especially in smaller articular spaces such as the carpus joints using MRI imaging [1,2]. Comparative studies have been carried out by several authors, and the results indicate that the RAMRIS score is still the most indicated [1,2,3], in which it shows a great correlation with the findings of computed tomography [4].

Synovial volumetry is also a precise and reproducible method, but it is as time-consuming as MRI, lasting from 1 to 2 hours, and is less conducive to repetition than MRI, which takes up

to 20 minutes to reproduce the suggested RAMRIS *score* criteria [5,6].

Therefore, the objective of this study to offer a new reading of MRI in the diagnosis and followup of RA, describing results obtained by several authors through the criteria of the OMERACT / RAMRIS group and suggesting it as a method of diagnosis and follow-up for the disease.

#### 2. THEORETICAL REFERENCE

## 2.1 Rheumatoid Arthritis (RA) and Its Diagnostic Media

RA is a chronic and progressive systemic inflammatory disease that mainly affects the joints, especially the small joints, but can affect several tissues [7].

The etiology of the disease remains unknown and is believed to be related to genetic, hormonal, environmental and immunological factors [8].

Its pathophysiology involves a nonspecific inflammatory response, activated by an unknown stimulus, which subsequently, an initial response of CD4 + T cells are induced, where it amplifies and perpetuates inflammation. Once activated T cells induce stimulation of polyclonal B cells and local production of FR. With the spread of tissue damage, other autoantigens are produced. Finally, the function of the synovial fibroblasts is altered so that they can acquire destructive characteristics that do not need the stimulation of T cells or macrophages, resulting in proliferative and invasive synovitis (the pannus articular), which invades the cartilage and the subchondral bone causing erosion [9,10,11].

The clinical onset of the disease may be variable; in general, RA has its onset with the symmetrical involvement of small joints, pain, morning stiffness and movement limitation for more than one hour [1].

It is a condition that affects 0.5% to 1% of the adult world population in all ethnic groups, but with a predominance of females on a scale that is about three times larger than males, fourth and sixth decades of life, despite records in all age groups [12,13,14,15]. The duration of symptoms, for RA to be defined as initial, varies according to the various authors [16,17].

Several studies report that RA evolves in four phases, the first phase being asymptomatic, in which genes of susceptibility and one or several triggering factors, eventually trigger the development of inflammation of the joint [18]. In a third stage, it evolves into a specific form of arthritis. In the last stage, the severity of arthritis is established [19].

Some authors reveal in their studies that RA has a clinical course and a variable prognosis from patient to patient, making it difficult to predict the severity of the disease at an early stage [20,21]. In view of the difficulty in performing a correct prognosis, several clinical, molecular, histological and imaging biomarkers have been identified in the approach of the patient with RA [22].

The ideal biomarker to diagnose RA early should meet at least 4 criteria: good sensitivity, good specificity, early presence and prognostic capacity [23].

Several studies aimed at monitoring the disease by means of diagnostic methods such as rheumatoid factor, an antibody directed against the IgG Fc portion, classically associated with RA and found in the serum of about 70% of the patients afflicted by the disease; such as antiprotein antibodies and citrullinated peptides [19]; cyclic citrullinated anti-peptide antibodies [3,24], and genetic evaluation [25].

Several imaging methods are used in the evaluation of RA, including conventional radiology, US, bone scintigraphy, computed tomography (CT), MRI and bone densitometry [26].

## 2.2 Bone Marrow EDEMA

Although not specific and well portrayed in traumatic, neoplastic, and degenerative processes, bone marrow edema is an important finding by MR imaging in patients afflicted with early-stage RA.

The definition of bone edema through Outcome Measures in Rheumatoid Arthritis Clinical Trials (OMERACT) is that of injury within the trabecular bone, with poorly defined margins and an increased water sign [6,8,27].

Bone edema and adjacent synovitis are related to the severity of inflammation, with edema being the independent predictor of erosion development [28,29]. Bone marrow edema is considered an early indicator of inflammation since its presence is correlated to increased levels of acute phase reactants (erythrocyte sedimentation rate and C-reactive protein) and scales for clinical evaluation of disease activity [30,31].

#### 2.3. Omeract – RAMRIS

The OMERACT group (Outcome Measures in Rheumatoid Arthritis Clinical Trials), it is a task force of rheumatologists, who establish clinical evaluation criteria for RA, using the RAMRIS (Rheumatoid method Arthritis Magnetic Resonance Image Scoring), developed to evaluate the inflammatory and destructive changes in the hands and wrists of patients afflicted by RA, and approved at the sixth OMERACT meeting as a useful evaluation/ comparative RA standard in MRI, being suggested by later longitudinal studies by several authors [1,2,32,33].

#### 2.4 Protocols Adopted in MR

In general, it is agreed among several authors that a differentiated protocol should be adopted for the best diagnosis of RA, and the devices to be used need a high magnetic field (> 0.6 T), preferably 1.5 T devices due to the use of STIR sequences and fat saturation [1,2,34,35].

In the present study, the following protocols and resources were used to optimize the RAMRIS evaluation: Two 1.5-T handsets (Siemens, Magneton, Philips, Achieva), wrist coil for wrist evaluation and phalangeal metacarpal joints of

Characteristics	Specifications
Regions of joints examined	Fist, from the second to fifth unilateral phalangeal metacarpal joint (the most painful)
Signs of MRI Damage	Edema, synovitis, erosion and tenosynovitis
Type of magnetic equipment	The field recommendation is 1.5 Tesla
Contrast	Gadolinium
Sequences	Coronal T1, axial T1, coronal T2 with fat saturation, axial with enhanced contrast and coronal T1 with fat saturation
Monitoring response therapy (punctuation)	OMERACT / RAMRIS*, Synovial Volume
	Measurement, Dynamic Punctuation with High Contrast

Table 1. Main pattern of RM in RA

OMERACT / RAMRIS: Measurement of Clinical Trials of Rheumatoid Arthritis / Magnetic Resonance Imaging System of RA

both hands in a comparative study, patients positioned in the lateral or lateral decubitus with immobilization to reduce possible movements [34]. The applied technique consisted of T1-w (weighted) spin-echo, T2-w spin-echo images with fat saturation, post-contrast (gadolinium) and coronal T1-w spin-echo sequences with fat saturation.

Images were obtained following the following parameters: 3mm of cut thickness without spacing between cuts, FoV of 130 x 130, a matrix of 230 x 256. For images T2-wo used repetition time was of 3500 msec, echo time of 60 msec and an echo train of 7. For T1-w images, we used repetition time of 500 msec and an echo time of 20 msec [34].

The contrast was Magnevist, Schering, using a manual injection of 0.1 mmol per kilogram body. The total time of examination was 35 minutes.

A brief guideline on the protocol adopted for the evaluation of RA in the hand and wrist was also described in the literature review study [1], suggesting that: the examination should start with coronal STIR or T2-weighted sequence with fat saturation, gradient echo T1- w isotropic 3D and coronal and axial T1 after contrast administration (gadolinium).

In [20] longitudinal study RA patients afflicted with RA in the foot and ankle, a 1.5-T Philips device and 4-channel body coil were acquired, simultaneously acquiring images of both feet [2]. All acquired images were satisfactory in all 29 patients with the application of the following protocol and parameters: axial T1-w 3D GRE (*gradient echo*) (2 mm of cut thickness, 1 mm of space between cuts, TR 17 ms, TE 4.6 ms, flip

angle 25); sagittal T1-w SE (Spin Echo) [cut-off thickness of 3.5 mm, 0.3 interspace, TR 609 ms, TE 19 ms, NSA 3 (Number of Signal Averages)]; sagittal T2 TSE with fat saturation (3.5 mm thickness of cut, 0.3 of space between cuts, TR 4785 ms, TE 150 ms, 4 NSA). Following administration of 15 ml of gadodiamide contrast (0.5 mmol / ml) the sagittal T1-w SE sequences with fat saturation (3.5 mm shear thickness, 0.3 shear space, TR 609 MS, TE 19 ms, 3 NSA), and axial T1 SE with fat saturation (3.0 mm of cut thickness, 0.3 of cut space, TR 609 ms, TE 19 ms, 3 NSA). In all sequences, the FoV was 10-14 and the matrix 256 x 217.

A brief compilation of the characteristics of RM to RA suggested by the same authors above and corresponding to the criteria of the OMERACT group, and RAMRIS system is depicted in Table 1.

## 3. MATERIALS AND METHODS

Articles, publications in editorials and master's dissertations were used in the bibliographical review criterion to which the present work is based. The collection took place in a virtual environment, at the bases of Google academic, Scielo, National Center for Biotechnology Information (NCBI), Database of the National Library of Medicine of the United States (PubMed) and in the digital library USP.

## 4. RESULTS

MRI has been shown to be the best diagnostic and monitoring method for RA, especially if applied within the criteria of the OMERACT group through RAMRIS, although reproduction is still limited due to its duration and cost. Other diagnostic methods, despite reproducing results similar to MRI, as demonstrated in comparative studies in the results of computed tomography and MRI, have not yet reproduced values as reliable as those provided by MRI. Such comparisons can be observed as shown in Table 2 according to the approach of some authors [4,5].

In addition to the advantages and disadvantages of the imaging methods used in the evaluation of RA patients, MR, in particular, identifies thickening synovial tissue as a result of the inflammatory process of rheumatoid arthritis. T1weighted images show low to intermediate signal intensity, and T2-weighted high signal intensity due to increased water content [1].

At MRI the synovitis signals include increased synovial volume, as well as water content and contrast enhancement (increase in signal intensity after intravenous injection of gadolinium-based contrast), demonstrated in Fig. 1 [36]. MRI demonstrates to be more sensitive than clinical examination in the diagnosis of synovitis and shows synovial inflammation in early AR [1, 37,38].

In RA the active hypertrophic synovial membrane eventually invades and causes erosion in

contiguous bone and cartilage. The same authors also note that contrast-enhanced T1 weighting images are considered sensitive and specific for the evaluation of acute synovitis. In an examination of the second phalangeal metacarpal joint using a minarthroscope and MRI, it showed post-contrast enhancement in 86% of patients with synovitis [36].

According to the evaluation of some authors, 93% of a cohort group of [25] RA patients had signs of wrist synovitis seen by MRI after 6 months of onset of symptoms. The same authors state that synovitis enhances rapidly after the intravenous administration of gadolinium-based contrast agents and with great intensity, unlike joint effusion, which does not enhance as soon as the contrast is administered [35]. This initial phase lasts about 5 minutes after injection. Images obtained 10 minutes after injection do not correctly delineate the extent of synovitis because gadolinium can be excreted into the joint synovial fluid. Pannus fibrotic, common in the late stage of RA, is relatively hypovascular after intravenous administration of gadolinium. With T2-weighted sequences, fibrotic pannus of intermediate to low signal intensity can be differentiated from acute synovitis and joint fluid [39,40,41].

Table 2. Advantages and disadvantages of the imaging methods used in the evaluation of<br/>patients with RA [5]

Methods	Benefits	Disadvantages
Conventional radiography	- Low cost - Easy access	<ul> <li>Two-dimensional representation of the three- dimensional lesion</li> <li>Exposure to ionizing radiation</li> <li>Low sensitivity for early bone damage</li> </ul>
Ultrasonography	<ul> <li>Intermediate cost</li> <li>The absence of ionizing radiation</li> <li>Allows examination of several joints</li> <li>Allows to guide diagnostic and therapeutic interventions</li> <li>Early detection of cartilage and bone damage.</li> </ul>	- Operator-dependent exam - Low sensitivity for changes in deep joints (hip)
Magnetic resonance imaging	<ul> <li>High sensitivity</li> <li>The absence of ionizing radiation</li> <li>Complementing the examination with contrast</li> <li>Early detection of bone and cartilage structural damage, and bone edema</li> </ul>	<ul> <li>High cost</li> <li>Limited availability of equipment</li> <li>Prolonged examination time</li> <li>Limitation of one examination per joint</li> </ul>

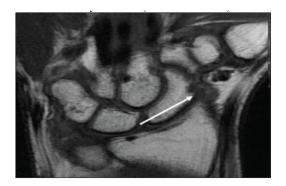

(A) Coronal T1-weighted MR image shows radiocarpal synovitis with low signal intensity (arrow) [35]

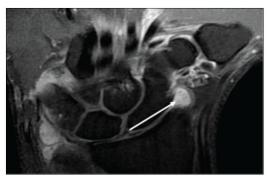

(B) Coronal T1-weighted MR imaging with gadolinium-enhanced fat suppression shows intense accentuation of radiocarpal synovitis [35]

## Fig.1. Synovitis in a 36-year-old man with early wrist RA (8 months duration) and normal radiographic examination

Magnetic resonance imaging has also been shown to be a non-invasive method with good diagnostic sensitivity, as reported in studies using MR images of early RA cuffs, shows that bone edema is a predictor of erosion development and also predicts functional outcome six years later [42]. Bone edema is an abnormality detected by MRI with an intense signal in fat suppressed sequences and may enhance after administration of contrast, as can be visualized in Fig. 2 according to the literature [17,35].

In comparison with imaging techniques, computed tomography presents approximate values in the calculation of the total volume of erosion caused by RA when compared to MRI, and may be valid in longitudinal studies to monitor the total volume of erosion [4].

MRI also detects erosions that aim to diagnose the prognosis of RA patients, these erosions shown in MRI in cuts followed up to six years, predict the progression of RA [33,43].

The definitions of erosions in T1-weighted images are shown with loss of low and normal signal intensity of cortical bone and loss of high and normal signal intensity from the bone marrow cavity, enhancing after administration of gadolinium-based contrast and high signal intensity in T2-weighted images and STIR [44], according to Fig. 3.

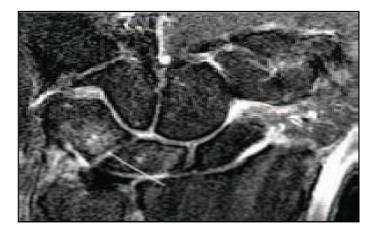

Fig. 2. Bone marrow edema in a 37-year-old man with early arthritis of the wrist. Coronal T2weighted MRI image shows pyramidal bone edema represented by high signal intensity (arrow) [35]

Contrast impregnation in erosions represents the inflammatory process of the synovial membrane and distinguishes erosions from cystic lesions filled with fluid [42].

The foramen nutrício in the carpal bones can be confused with small erosions in certain sequences. Similarly, interosseous insertions of ligaments in the carpal bones may mimic erosions [1]. In this case, attention is needed, since small erosion-like lesions were identified in two cut planes in about 2% of the metacarpal bones and wrists of healthy people, with no enhancement in these lesions after administration of gadolinium-based contrast and without association with bone edema [45].

Signs of tenosynovitis in MR images include fluid in the tendon sheath, increased thickening and contrast enhancement of the synovial membrane of the tendon sheath [35], as shown in Fig. 4. The same authors also note in their work that small amounts of fluid are normally seen in the wrist tendon cuffs of healthy people, especially in the extensor compartments. When the diameter of the fluid in the tendon sheath is less than the corresponding diameter of the tendon, the fluid can be considered normal.

Contrast impregnation in the synovial membrane of the tendon sheath is considered a sign of tenosynovitis. Tenenosynovitis is clinically significant in early RA since joint synovitis and tenosynovitis represent the inflammatory process of RA. Tenenosynovitis, in patients with early RA, exceeds joint synovitis during the onset of inflammation [46].

Dorsal tenosynovitis of the wrist is associated with tendon rupture, described as the invasion by the synovial membrane of the sheath in the tendon and the friction thereof against eroded bony margins [30].

Studies have shown that the OMERACT / RAMRIS criteria in RA patients in the feet also yielded reliable results [2]. The RAMRIS system of the OMERACT group has been shown to be capable of guiding better diagnostic evaluations and demonstrating therapeutic efficacy when using the disease-modifying drugs, although MRI or OMERACT group have not yet demonstrated efficacy in early diagnosis and only in the early stages of RA.

#### 5. DISCUSSION

Methods that try to improve the assessment of RA in its various stages are necessary, especially when trying to prove the efficacy of medicines that fight the disease. An example of this type of method is the pioneering pilot study on Dynamic Contrast-Enhancement MRI (DCE-MRI), which included 10 rituximab-treated patients with rheumatoid arthritis [47]. MRI wrist acquisitions were made from 4 to 24 weeks of treatment and evaluated within the criteria of RAMRIS and DCE-MRI. It was verified throughout the study that the RAMRIS did not alterations. whereas DCE-MRI present suggested improvement through the treatment of rituximab.

Diagnostic criteria such as these promote expectations and prove therapeutic efficacy, being important factors throughout the treatment of patients with RA, but are still poorly reproducible methods due to their dependence on the operator and the need for well trained and experienced professionals in their evaluative criteria. Access to the necessary technology.

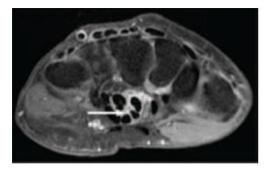

(A) T1 unweighted axial MRI and T1 axial and coronal T1 MRI with fat suppression and gadolinium accentuation [35]

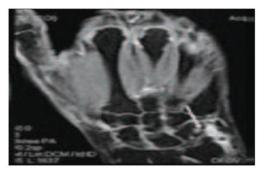

(B) Erosion in pyramidal bone enhanced after gadolinium (arrow). Synovitis is seen in the wrist. (right) [35].

Fig. 3. Erosions in T1-weighted images

#### Da Silva et al.; IJTDH, 31(4): 1-11, 2018; Article no.IJTDH.42095

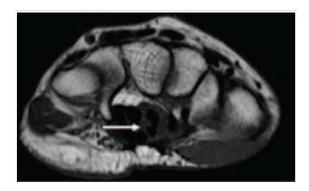

(A) Axial T1-weighted MR (left) [35].

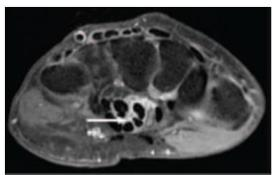

(B) Axial T1 MRI with fat suppression and gadolinium enhancement shows flexor tenosynovitis with intense stress (arrow) and minimal extensor tenosynovitis with moderate accentuation under the arrowhead (right) [35].

## Fig. 4. Tenosynovitis in a 53-year-old woman with early arthritis of the wrist (16 months duration) and normal radiographic examination

In view of these limitations, the present study considered the criteria of the OMERACT group for RAMRIS to be easier to reproduce in routine, which was applied and validated as effective by several studies of the theoretical reference to which this work was based.

Aimed as effective in longitudinal studies described in the literature [2], the RA score method using RM (RAMRIS) demonstrates a current advantage over other methods of easy access and reproduction [4]. On the other hand, ultrasound shows dynamism in the study of several ioints and the absence of contraindications of the method, besides the lower cost, are advantages in relation to MRI, being able to even diagnose joint lesions and inflammatory activity early, but it needs an experienced operator to do so [5].

Other studies have been able to report through computed tomography to reach similar values in relation to MRI through the evaluation criteria of the RAMRIS in the study of articular space of the wrist of 14 patients with RA and 1 healthy patient for control. However, computerized tomography is known to be invasive because it uses ionizing radiation, is less sensitive than MRI, and has a similar cost [4,48].

In relation to the protocol applied in rich detail, this protocol is easily reproduced in most of the services and requiring for its realization of experienced professional and adequate equipment [34]. Radiologists trained in the evaluation of RA within the parameters of the OMERACT group are required and were the evaluators of the protocols applied in the studies cited in this study [49,50,51].

Different regions of the body that may also be afflicted by AR, such as the hip, are still poorly studied within the RAMRIS criteria, a fact noted in the paucity of studies addressing the problem, but their diagnosis has been validated as satisfactory through MRI as demonstrated in a study that sought to verify the main findings of RA by MR [49,51].

At this point, it is intended for a future study the evaluation of regions less studied within the RAMRIS method, such as the elbow, for validation of the efficacy of the method in regions other than wrists, hands and feet.

#### **5. CONCLUSION**

Based on the consulted reference it was verified that the protocols that optimize the study of the RAMRIS method can be reproduced in most services, requiring radiologists trained in the criteria of the OMERACT group to be introduced to their routines. Because it is a differential assessment of RA, the diagnosis and confirmation of therapeutic efficacy may be better observed, but it is not useful in the early diagnosis of RA. One should think of the same differentiated evaluation of other regions of the body afflicted by RA, such as elbow or hip.

MRI already produces high-quality images for the evaluation of cartilaginous degenerations, synovitis, erosions, requiring specific criteria to evaluate RA to verify therapeutic efficacy in patients responding or not to the treatment adopted.

## CONSENT

It is not applicable.

### ETHICAL APPROVAL

It is not applicable.

#### ACKNOWLEDGEMENTS

We would like to thank the CIMAS Institute of Education for its support in carrying out this work; to collaborators Daniele Salgado de Sousa and Vitor Hugo Auzier Lima, who reviewed the manuscript and made the necessary corrections.

### **COMPETING INTERESTS**

Authors have declared that no competing interests exist.

## REFERENCES

- 1. Junior T, Rolim R, Kakehasi AM. Magnetic resonance imaging in rheumatoid arthritis. Rev Bras Reumatol. 2011;51(6):629 641.
- Baan H, Bezooijen R, Avenarius JK, Dubbeldam R, Drossaers-bakker WK, Van de Laar MA. Magnetic resonance imaging of the rheumatic foot according to the RAMRIS system is reliable. The Journal of Rheumatology. 2011;38:6.
- Visser H. Early diagnosis of rheumatoid arthritis. Best Pract & Res Clin Rheum. 2005;19:55-72.
- 4. Dohn UM, Conaghan PG, Eshed I, Boonen A, Boyesen P, Peterfy CG, Lillegraven S, Ejbjerg B, Gandjbakhch F, Bird P, Foltz V, Genant HK, Haavardsholm, E, MC queen FM, Ostergaard M. The OMERACT-RAMRIS rheumatoid arthritis magnetic resonance imaging joint space narrowing score: Intrareader and interreader reability and agreement with computed tomography and conventional radiography. Journal Rheumatol. 2014;41:392-397.

- Mota LMH, Cruz BA, Brenol CV, Pereira IA, Fronza LS, Bertolo BM, De Freitas MVC, Silva NA, Louzada-Junior P, Nogueira-Barbosa MH. Magnetic resonance in rheumatoid arthritis. Rev Bras Reumatol. 2011;51(6):535-538.
- Kelly AK, et al. Outcome measures in rheumatology - interventions for medication adherence (OMERACT-Adherence) core domain set for trials of interventions for medication adherence in rheumatology: 5 Phase Study Protocol. Trials; 2018.
- 7. Kumar V. Robbins Basic pathology. 9<sup>th</sup> Ed. Rio de Janeiro. Elsevier. 2013;928.
- Jasvinder A, Dowsey M, Choong PF. Patient endorsement of the outcome measures in rheumatology (OMERACT) Total Joint Replacement (TJR) clinical trial draft core domain set. BMC Musculoskeletal Disorders; 2017.
- Lipsky PE. Rheumatoid arthritis. In Fauci, Braunwald, Isselbacher, et al. eds. Harrison's principles of internal medicine, 14<sup>a</sup> ed. New York, Mc Graw-Hill. 1998; 1880-1888.
- Scutellari PN, Orzincolo C. Rheumatoid arthritis: Sequences. Eur Journal Radiol. 1998;27(1):31-8.
- Vítule LF. Magnetic resonance imaging of the dominant hand in early rheumatoid arthritis: Correlation with conventional radiology. (Doctoral Thesis), Faculty of Medicine of the University of São Paulo, Department of Radiology; 2006.
- Alarcón GS. Epidemiology of rheumatoid arthritis. Rheumatic Disease Clinics of North America. 1995;21:589-604.
- Harris ED, Firestein GS. Clinical features of rheumatoid arthritis. In: Firestein GS, Budd RC, Jr EDH, Mcinnes IB, Ruddy S, Sergent JS. editors. Kelley's textbook of rheumatology. Philadelphia: Mosby; 2008.
- Marques Neto JF, Gonçalves ET; Langen LFOB; Cunha MFL, Radominski S, Oliveira SM, Cury SE, Medeiros F, Sampaio GC. Multicentric study of the prevalence of adult rheumatoid arthritis in Brazilian population samples. Rev Bras Reumatol. 1993;33:169-73.
- 15. Lee DM, Weinblatt ME. Rheumatoid arthritis. Lancet. 2001;15(358):903-11.
- 16. Mota LMHD, Laurindo IMM, Santos Neto LLD. Initial rheumatoid arthritis: Concepts. Journal of the Brazilian Medical Association. 2010;56:227-229.

- 17. Castro-rueda H, Kavanaugh A. Biologic therapy for early rheumatoid arthritis: The latest evidence. Curr Opin Rheumatol. 2008;20:314-9.
- Dixon WG, Symmons DP. Does early rheumatoid arthritis exist? Best Pract Res Clin Rheumatol. 2005;19(1):37-53.
- Monteiro SSO. Biomarkers in early rheumatoid arthritis. Dissertation (Master's Degree in Medicine), 51 f. Faculty of Medicine of the University of Porto; 2012.
- 20. Sewerin P, Schneider M, Ostendorf B. Rheumatoid arthritis magnetic resonance imaging score predicts therapy response: Results of the german arthromark cohort. The Journal of Rheumatology; 2018.
- 21. Caldana WCI, Ciconelli RM, Juliano Y, Fernandes ARC. MRI of the hip in the evaluation of patients with rheumatoid arthritis: A descriptive study. Radiol Bras. 2005;38:255-60.
- 22. Lindstrom TM, Robinson WH. Biomarkers for rheumatoid arthritis: Making it personal. Scand J Clin Lab Invest Suppl. 2010;242: 79-84.
- 23. Van Venrooij WJ, Zendman AJ, Pruijn GJ. Autoantibodies to citrullinated antigens in (early) rheumatoid arthritis. Autoimmun Rev. 2006;6(1):37-41.
- 24. Renaudineau Y, Jamin C, Saraux A, Youinou P. Rheumatoid factor on a da daily basis. Autoimmunity. 2005;38:11-16.
- Schellekens GA, Visser H, De Jong BA, Van den Hoogen FH, Hazes JM, Breedveld FC, Van Venrooij WJ. The diagnostic properties of rheumatoid arthritis antibodies recognizing a cyclic citrullinated peptide. Arthritis Rheum. 2000; 43(1):155-63.
- 26. Brown AK, Wakefield RJ, Conaghan PG, Karim Z, O'Connor PJ, Emery P. New approaches to imaging early inflammatory arthritis. Clin Exp Rheumatol. 2004;22:18-25.
- Aletaha D, Neogi T, Silman AJ, Funovits J, 27. Felson DT, Bingham CO, Birnbaum NS, Burmester GR, Bykerk VP, Cohen MD, Combe B, Costenbader KH, Dougados M, Emery P, Ferraccioli G, Hazes JM, Hobbs K, Huizinga TW, Kavanaugh A, Kay J, Kvien TK, Laing T, Mease P, Ménard HA, LW, Naden RL, Pincus T, Moreland Smolen JS, stanislawska-biernat, Ε, Symmons D, Tak PP, Upchurch KS, Vencovsky J, Wolfe F, Hawker G. Rheumatoid arthritis classification criteria: An American college of rheumatology/

european league against rheumatism collaborative initiative. Ann Rheum Dis. 2010;69:1580-8.

- 28. Raza K, Filer A. Predicting the development of RA in patients with early undifferentiated arthritis. Best Pract Res Clin Rheumatol. 2009;23(1):25–36.
- 29. Karasick D, Schweitzer ME. The os trigonum syndrome: imaging features. AJR Am J Roentgenol. 1996;166:125–9.
- Ghozlan R, Vacher H. Where is imaging going in rheumatology? Best Pract Clin Rheumatol. 2009;14(4):617–33.
- Peterfy CG. Magnetic resonance imaging of rheumatoid arthritis: The evolution of clinical applications through clinical trials. Semin Arthritis Rheum. 2001;30(6):375– 96.
- Mackie SL, et al. The OMERACT core domain set for outcome measures for clinical trials in polymyalgia rheumatica. Journal of Rheumatology; 2017.
- Mcqueen F, Ostergaard M, Conaghan P, Shnier R, Peterfy C, Bird P, O'Connor P, Ejbjerg B, Klarlund M, Stewart N, Emery P, Shnier R, Genant HM. OMERACT Rheumatoid arthritis magnetic lassere resonance imaging studies. Exercise 3: An international multicenter reliability study using the RA-MRI Score. Journal Rheumatol. 2003;30(6):1366-75.
- Cyteval C, Miguel A, Hoa D, Daures JP, Mariette X, Combe B. Rheumatoid arthritis of the hand: Monitoring with a simplified MR imaging scoring method-preliminary assessment. Radiology. 2010;256:863-9.
- Zorzi LA, Da Silveira IG, Von Mühlen CA. New perspectives for the diagnosis of rheumatoid arthritis. AMRIGS Magazine. Porto Alegre. 2000;44(3):168-173.
- Almeida MSTM, Almeida JVM, Bertolo MB. Demographic and clinical characteristics of patients with rheumatoid arthritis in Piauí, Brazil - evaluation of 98 patients. Brazilian Journal of Rheumatology (RBR). 2014;54: 360–365.
- Conaghan PG, Ejbjerg B, Lassere M, Bird P, Peterfy C, Emery P, MCqueen F, Haavardsholm E, O'Connor P, Edmonds J, Genant H, Ostergaard M. A multicenter reliability study of extremity-magnetic resonance imaging in the longitudinal evaluation of rheumatoid arthritis. Journal Rheumatol. 2007;34:857–8.
- Hetland ML, Stengaard-pedersen K, Junker P, Ostergaard M, Ejbjerg BJ, Jacobsen S, Lottenburger T, Hansen I,

Tarp U, Andersen LS, Svendsen A, Pedersen JK, Lauridsen UB, Ellingsen T, Lindegaard H, Podenphant J, Vestergaard A, Jurik AG, Horslev-petersen K. Radiographic progression and remission rates in early rheumatoid arthritis – MRI bone oedema and anti-CCP predicted radiographic progression in the 5-year extension of the double-blind randomized CIMESTRA trial. Ann Rheum Dis. 2010; 69(10):1789–95.

- 39. Freeston JE, Bird P, Conaghan PG. The role of MRI in rheumatoid arthritis: Research and clinical issues. Curr Opin Rheumatol. 2009;21(2):95-101.
- 40. Kirkham JJ, Mike C, Paula RW. A methodological approach for assessing the uptake of core outcome sets using ClinicalTrials.gov: Findings from a review of randomised controlled trials of rheumatoid arthritis. BMJ; 2017.
- Tamai K, Yamato M, Yamaguchi T, Ohno W. Dynamic magnetic resonance imaging for the evaluation of synovitis in patients with rheumatoid arthritis. Arthritis Rheum. 1994;37(8):1151-1157.
- 42. Conaghan PG, O'Connor P, Mcgonagle D, Astin P, Wakefield R., Gibbon WW, Quinn M, Karim Z, Green MJ, Proudman S, Isaacs J, Emery P. Elucidation of the relationship between synovitis and bone damage: A randomized magnetic resonance imaging study of individual joints in patients with early rheumatoid arthritis. Arthritis Rheum. 2003;48:64–7.
- 43. Boyesen P, Haavardsholm EA, Ostergaard M, Van der Heijden D, Sesseng S, Kvien TK. MRI in early rheumatoid arthritis: Synovitis and bone marrow oedema are independent predictors of subsequent radiographic progression. Ann Rheum Dis. 2010;70:428-33.
- 44. Ostergaard M, Ejbjerg B, Szkudlarek M. Imaging in early rheumatoid arthritis: Roles of magnetic resonance imaging, ultrasonography, conventional radiography and computed tomography. Best Pract Res Clin Rheumatol. 2005;19(1):91–116.

- 45. Ejbjerg B, Narvestad E, Rostrup E, Szkudlarek M, Jacobsen S, Thomsen HS, Ostergaard M. Magnetic resonance imaging of wrist and finger joints in healthy subjects occasionally shows changes resembling erosions and synovitis as seen in rheumatoid arthritis. Arthritis Rheum. 2004;50:1097-106.
- Eshed I, Feist E, Althoff CE, Hamm B, Konen E, Burmester GR, Backhaus M, Hermann KG. Tenosynovitis of the flexor tendons of the hand detected by MRI: An early indicator of rheumatoid arthritis. Rheumatology (Oxford). 2009;48:887-91.
- 47. Cimmino MA, Parodi M, Zampogna G, Boesen M, Kubassova O, Barbieri F. Dynamiccontrast-enhanced, extremity dedicated MRI identifies synovitis changes in the follow-up of rheumatoid arthritis patients treated with rituximab. Clin Exp Rheumatol. 2014;32:647-52.
- 48. Dohn UM, Ejbjerg BJ, Hasselguist M, Narvestad E, Court-payen M, Szkudlarek M, Moller J, Thomsen HS, Ostergaard M. Rheumatoid arthritis bone erosion volumes on CT and MRI: Reliability and correlations with erosion scores on CT, MRI and radiography. Ann Rheum Dis. 2007;66: 1388-92.
- König H, Sieper J, Wolf KJ. Rheumatoid arthritis: Evaluation of hypervascular and fibrous pannus with dynamic MR imaging enhanced with Gd-DTPA. Radiology. 1990;176(2):473-477.
- 50. Haavardsholm EA, Ostergaard M, Ejbjerg BJ, Kvan NP, Uhlig TA, Lilleas FG, Kvien TK. Reliability and sensitivity to change of the OMERACT rheumatoid arthritis magnetic resonance imaging score in a multireader, longitudinal setting. Arthritis & Rheumatism. 2005;52:3860-67.
- 51. Hodgson RJ, O'Connor P, Moots R. MRI of rheumatoid arthritis image quantification for the assessment of disease activity, progression and response to therapy. Rheumatology. 2008;47(1):13–21.

© 2018 Da Silva et al.; This is an Open Access article distributed under the terms of the Creative Commons Attribution License (http://creativecommons.org/licenses/by/4.0), which permits unrestricted use, distribution, and reproduction in any medium, provided the original work is properly cited.

Peer-review history: The peer review history for this paper can be accessed here: http://www.sciencedomain.org/review-history/25745